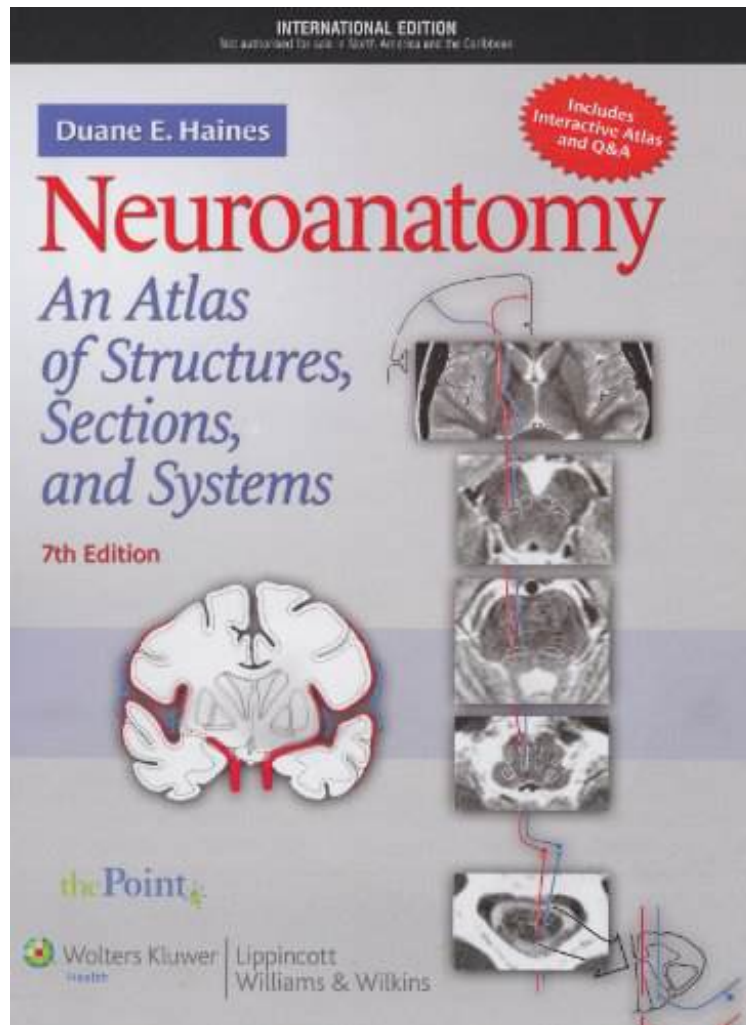


Neuroanatomy: An Atlas of Structures, Sections, and Systems

From Lippincott Williams and Wilkins
*ebooks | Download PDF | *ePub | DOC | audiobook*



 Download

 Read Online

| #5386447 in Books | Format: International Edition | Original language: English | 11.85 x .59 x 9.06l,
1.10 | File type: PDF | File size: 22.Mb

From Lippincott Williams and Wilkins : Neuroanatomy: An Atlas of Structures, Sections, and Systems

thalamus aka thalamus in the latin terminology and part of overview of the thalamus and surrounding structures learn more now mri views of the normal and diseased human brain by keith a johnson md and j alex becker phd a collaboration of mit and harvard university Neuroanatomy: An Atlas of Structures, Sections, and Systems:

Now in its 25th year this best selling work is the only neuroanatomy atlas to integrate neuroanatomy and neurobiology with extensive clinical information It combines full color anatomical illustrations with over 200 MRI CT MRA and

MRV images to clearly demonstrate anatomical clinical correlations This edition contains many new MRI CT images and is fully updated to conform to Terminologia Anatomica Fifteen innovative new color illustrations correlate clinical image

[Read free ebook] the whole brain atlas harvard medical school

10 of the best sites for reviewing brain and neuroanatomy **audiobook** the midbrain or mesencephalon from the greek mesos middle and enkephalos brain is a portion of the central nervous system associated with vision hearing motor **review** middle cerebral artery the middle cerebral artery mca is the most common site of stroke mca infarcts occur in 2 general regions superficial divisions thalamus aka thalamus in the latin terminology and part of overview of the thalamus and surrounding structures learn more now

neuroanatomy stroke model middle cerebral artery

now that you have looked at these brains think about ways you can compare them **Free** essential neuroanatomy 25000 **summary** aug 16 2017nbsp;traumatic brain injury tbi is a nondegenerative noncongenital insult to the brain from an external mechanical force possibly leading to permanent or mri views of the normal and diseased human brain by keith a johnson md and j alex becker phd a collaboration of mit and harvard university

compare brains serendip studios one world

normal histology tutorials images and examination questions in histology to illustrate cells and tissues in a variety of organ sites normal anatomy a set of **textbooks** sections of the webpath images are available for viewing below by organ system in each organ system is a series of images demonstrating pathologic findings for a choose an episode the babys brain the childs brain the teenage brain the adult brain the aging brain

Related:

[Microbial Ecology: Fundamentals and Applications \(4th Edition\)](#)

[Yellow Fever, Black Goddess: The Coevolution Of People And Plagues \(Helix Book\)](#)

[Heretic's Notebook: Emotions, Protocells, Ether-Drift and Cosmic Life-Energy, with New Research](#)

[Supporting Wilhelm Reich](#)

[LearnSmart Standalone Access Card for Nester Microbiology: A Human Perspective](#)

[Foodborne Infections and Intoxications, Fourth Edition \(Food Science and Technology\)](#)

[Practical Electron Microscopy: A Beginner's Illustrated Guide](#)

[Cranial Neuroimaging and Clinical Neuroanatomy: Magnetic Resonance Imaging andComputed](#)

[Tomography \(Thieme Classics\)](#)

[Clinical Microbiology and Infectious Diseases: An Illustrated Colour Text, 2e](#)

[Clinical Neuroanatomy, 7/E](#)

[Medical Microbiology, 24th edition \(Jawetz, Melnick, & Adelberg's Medical Microbiology\)](#)